

Patient Name	Mr. GIRISH BABU	Client Name	SARASWATI HOSPITAL	Specimen Received	15/04/2018
Age/Sex	58/M	Client Code		Specimen Type	Tissue
Patient ID	011804150005	Ref. Doctor		Collection Date	15/04/2018
Specimen ID	MOLQ/B-295/18			Report Date	19/04/2018

SURGICAL PATHOLOGY REPORT

RIGHT HEAL.

DIAGNOSIS

BENIGN MESENCHYMAL LESION.

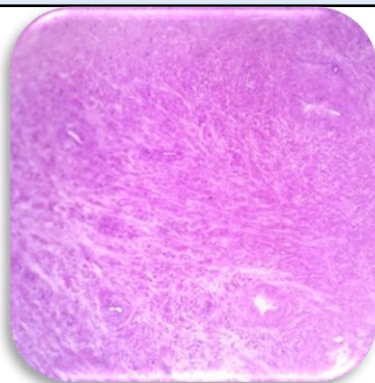

SPECIMEN

Right heal.

GROSS

1) Received 2.1 x 1.8 cm greyish white tissue piece.

Microscopy

- 1) Section examined shows fibrocollagenous tissue with muscle bundle with blood vessel.
- 2) No malignant cell seen.

Note : All biopsy specimen will be stored for 15 (fifteen) days, block and slides for 5 (five) years only from the time of receipt at the laboratory. No request ,for any of the above ,will be entertained after the due date.

Reference

- i) Rosai and Ackerman's Surgical Pathology.
- ii) Modern Surgical Pathology.

Gulshan Yadav, MD
Consultant Pathologist