

Patient Name	Mr. RAHUL	Client Name	VEDIC HOSPITAL Gurgaon	Specimen Received	12/04/2018
Age/Sex	30/M			Specimen Type	Tissue
Patient ID	011804120122	Client Code	MolQ1492CM	Collection Date	12/04/2018
Specimen ID	MOLQ/B-287/18	Ref. Doctor		Report Date	18/04/2018

SURGICAL PATHOLOGY REPORT

APPENDIX.

DIAGNOSIS

ACCUTE APPENDICITIS .

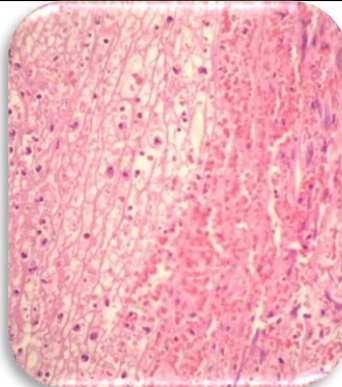

SPECIMEN

Appendix .

GROSS

1) Received 5.2 x 1.2cm long appendix.

Microscopy

1) Section examined shows sub mucosal glands, (Fibrocollagenous tissue) Blood vessel and inflammatory cell.

Note : All biopsy specimen will be stored for 15 (fifteen) days, block and slides for 5 (five) years only from the time of receipt at the laboratory. No request ,for any of the above ,will be entertained after the due date.

Reference

- i) Rosai and Ackerman's Surgical Pathology.
- ii) Modern Surgical Pathology.

Gulshan Yadav, MD
Consultant Pathologist

Report generated at MolQ Laboratory, Gurgaon