

Patient Name	Mrs. MANJU DEVI	Client Name	Accurate Path (C), Agra	Specimen Received	07/04/2018
Age/Sex	35/F	Client Code	MolQ1671CM	Specimen Type	Tissue
Patient ID	011804060302	Ref. Doctor		Collection Date	07/04/2018
Specimen ID	MOLQ/B-268/18			Report Date	16/04/2018

SURGICAL PATHOLOGY REPORT

Uterus.

DIAGNOSIS

CHRONIC CERVICITIS.

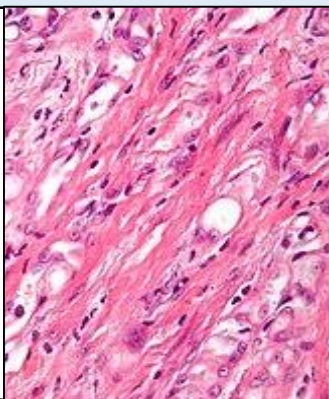

SPECIMEN

Uterus.

GROSS

- 1) Received 9.4x4.3cm long uterus with cervix with unilateral adnexa.
- 2) Ovary size 3x3cm with small multiple cysts size 1x2cm.

Microscopy

1. Section examined shows small endometrium gland and proliferative phase.
2. Myometrium shows vessel bundle, cervix shows mononuclear inflammatory cell.
3. Ovary shows simple cyst and tube unremarkable.

Note : All biopsy specimen will be stored for 15 (fifteen)days, block and slides for 5(five) years only from the time of receipt at the laboratory. No request ,for any of the above ,will be entertained after the due date.

Reference

- i) Rosai and Ackerman's Surgical Pathology.
- ii) Modern Surgical Pathology.

Dr. Gulshan Yadav, MD
Consultant Pathologist

Report generated at MolQ Laboratory, Gurgaon