

<b>Patient Name</b>	Mr. ARYAN CHAUHAN	<b>Client Name</b>	Lifeaid Wellness Centre	<b>Specimen Received</b>	07/04/2018
<b>Age/Sex</b>	16/M	<b>Client Code</b>	MolQ1476CM	<b>Specimen Type</b>	Tissue
<b>Patient ID</b>	011804070015	<b>Ref. Doctor</b>		<b>Collection Date</b>	07/04/2018
<b>Specimen ID</b>	MOLQ/B-269/18			<b>Report Date</b>	14/04/2018

## SURGICAL PATHOLOGY REPORT

### Appendix.

#### DIAGNOSIS

**ACUTE APPENDICITIS.**

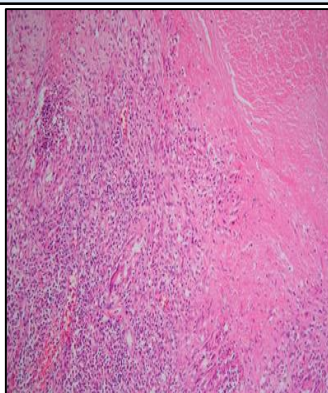

#### SPECIMEN

Appendix.

#### GROSS

- Received 6.8x1.8cm long appendix. Cut section shows faecolith.

#### Microscopy

- Section examined shows sub mucosal cell (Fibrocollagenous tissue) Blood vessel and inflammatory cell.

**Note :** All biopsy specimen will be stored for 15 (fifteen)days, block and slides for 5(five) years only from the time of receipt at the laboratory. No request ,for any of the above ,will be entertained after the due date.

#### Reference

- Rosai and Ackerman's Surgical Pathology.
- Modern Surgical Pathology.

**Dr. Gulshan Yadav, MD**  
**Consultant Pathologist**