

Patient Name	DR. SANJIV	Client Name	Noble Diagnostic, Rohtak	Specimen Received	06/04/2018
Age/Sex	31/M	Client Code	MolQ1690CM	Specimen Type	Tissue
Patient ID	011804060282	Ref. Doctor		Collection Date	06/04/2018
Specimen ID	MOLQ/B-267/18			Report Date	12/04/2018

SURGICAL PATHOLOGY REPORT

Appendix.

DIAGNOSIS

ACUTE APPENDICITIS.

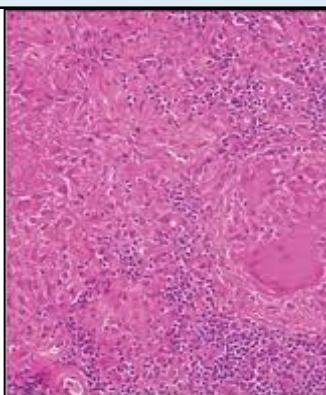

SPECIMEN

Appendix.

GROSS

- 1) Received 5x1.2cm long appendix.
- 2) Cut section shows fecolith.

Microscopy

1. Section examined shows sub mucosal cell, Fibrocollagenous tissue, Blood vessel and inflammatory cell.

Note : All biopsy specimen will be stored for 15 (fifteen)days, block and slides for 5(five) years only from the time of receipt at the laboratory. No request ,for any of the above ,will be entertained after the due date.

Reference

- i) Rosai and Ackerman's Surgical Pathology.
- ii) Modern Surgical Pathology.

Dr. Gulshan Yadav, MD
Consultant Pathologist