

Patient Name	Mr. RAM CHANDER	Client Name	Ortho Plus Clinic	Specimen Received	02/04/2018
Age/Sex	55/M	Client Code	MolQ1750P	Specimen Type	Tissue
Patient ID	011804020028	Ref. Doctor		Collection Date	02/04/2018
Specimen ID	MOLQ/B-243/18			Report Date	10/04/2018

SURGICAL PATHOLOGY REPORT

Right knee synovial tissue.

DIAGNOSIS

Chronic synovitis (Rheumatoid to be ruled out)

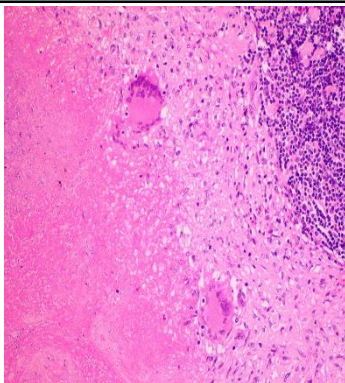

SPECIMEN

Right knee synovial tissue.

GROSS

- 1) Received two tissue pieces 3x4cm and 2.5x2 cm yellowish and grayish white.

Microscopy

1. Section examined shows fibro collagenous tissue with large number of blood vessels and inflammatory cells (plasma cells, polymorph).
2. Section also shows mature adipose cells.
3. No malignant and no granuloma seen.

Note : All biopsy specimen will be stored for 15 (fifteen)days, block and slides for 5(five) years only from the time of receipt at the laboratory. No request ,for any of the above ,will be entertained after the due date.

Reference

- i) Rosai and Ackerman's Surgical Pathology.
- ii) Modern Surgical Pathology.

A handwritten signature in black ink, appearing to read 'Gulshan', written over a light blue rectangular background.

Gulshan Yadav, MD
Consultant Pathologist