

Patient Name	Mr. JATIN	Client Name	Chirag Diagnostics	Specimen Received	31/03/2018
Age/Sex	13/M	Client Code	MolQ1214CM	Specimen Type	Tissue
Patient ID	011803310020	Ref. Doctor		Collection Date	31/03/2018
Specimen ID	MOLQ/B-239/18			Report Date	07/04/2018

SURGICAL PATHOLOGY REPORT

Appendix .

DIAGNOSIS

ACUTE APPENDICITIS.

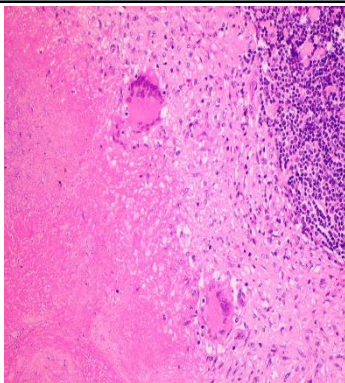

SPECIMEN

Appendix .

GROSS

1) Received 5x1.1cm long appendix.

Microscopy

1) Section examined shows sub mucosal cell (Fibrocollagenous tissue) Blood vessel and inflammatory cell.

Note : All biopsy specimen will be stored for 15 (fifteen)days, block and slides for 5(five) years only from the time of receipt at the laboratory. No request ,for any of the above ,will be entertained after the due date.

Reference

- i) Rosai and Ackerman's Surgical Pathology.
- ii) Modern Surgical Pathology.

Gulshan Yadav, MD
Consultant Pathologist

Report generated at MolQ Laboratory, Gurgaon