

Patient Name	Mrs. SANDHYA	Client Name	Chirag Diagnostics	Specimen Received	22/03/2018
Age/Sex	42/F	Client Code	MolQ1214CM	Specimen Type	Tissue
Patient ID	011803220277	Ref. Doctor		Collection Date	22/03/2018
Specimen ID	MOLQ/B-216/18			Report Date	04/04/2018

SURGICAL PATHOLOGY REPORT

Left breast lump.

DIAGNOSIS

FIBROCYSTIC DISEASE.

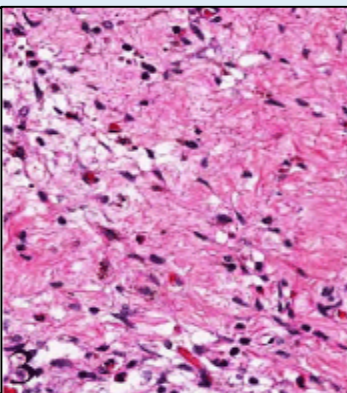

SPECIMEN

Left breast lump.

GROSS

- 1) Received 4x5cm cystic tissue piece. Cut section shows clean fluid.
- 2) Received 4x5cm greyish white tissue piece. Cut section shows straw color fluid.

Microscopy

- 1) Section examined shows large number of dilated ducts with ductal cells having cuboidal lining epithelium with small round nucleus and fibrocollagenous tissue. No granuloma and no malignant cell seen.
- 2) Section examined shows large number of dilated ducts with ductal cells having cuboidal lining epithelium with small round nucleus and fibrocollagenous tissue. No granuloma and no malignant cell seen.

Note : All biopsy specimen will be stored for 15 (fifteen)days, block and slides for 5(five) years only from the time of receipt at the laboratory. No request ,for any of the above ,will be entertained after the due date.

Reference

- i) Rosai and Ackerman's Surgical Pathology.
- ii) Modern Surgical Pathology.

Gulshan Yadav, MD
Consultant Pathologist