

Patient Name	Mrs. KAVITA	Client Name	Swastik Path Lab,	Specimen Received	30/03/2018
Age/Sex	36/F		Badshahpur	Specimen Type	Tissue
Patient ID	011803300114	Client Code	MolQ1512P	Collection Date	30/03/2018
Specimen ID	MOLQ/B-237/18	Ref. Doctor		Report Date	04/04/2018

SURGICAL PATHOLOGY REPORT

Leiomyoma ,Uterus with cervix.

DIAGNOSIS

LEIOMYOMA.

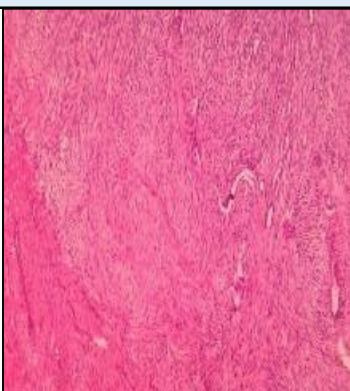

SPECIMEN

Uterus with cervix.

GROSS

- 1) Received 10x6cm uterus with cervix with bilateral adnexa.
- 2) Ovary size 3x2cm and 3.1x2.1cm endometrium thickness 1cm with fibroid size 2.5x3cm.

Microscopy

- 1) Section examined shows small endometrial gland in proliferative phase.
- 2) Myometrium show muscle bundle.
- 3) Cervix shows mononuclear inflammatory cell.
- 4) Fibroid shows interlacing muscle bundle.
- 5) Ovary shows luteal cyst and tube unremarkable.
- 6) Other Ovary shows luteal cyst and tube unremarkable.

Note : All biopsy specimen will be stored for 15 (fifteen)days, block and slides for 5(five) years only from the time of receipt at the laboratory. No request ,for any of the above ,will be entertained after the due date.

Reference

- i) Rosai and Ackerman's Surgical Pathology.
- ii) Modern Surgical Pathology.

A handwritten signature in black ink, appearing to read 'Gulshan', written over a light-colored rectangular background.

Gulshan Yadav, MD
Consultant Pathologist