

Patient Name	Mr. VIPIN	Client Name	Life Cure Diagnostic	Specimen Received	29/03/2018
Age/Sex	32/M	Centre		Specimen Type	Tissue
Patient ID	011803290140	Client Code	MolQ1263A	Collection Date	29/03/2018
Specimen ID	MOLQ/B-234/18	Ref. Doctor		Report Date	04/04/2018

SURGICAL PATHOLOGY REPORT

Left leg calf.

DIAGNOSIS

PYOGENIC GRANULOMA.

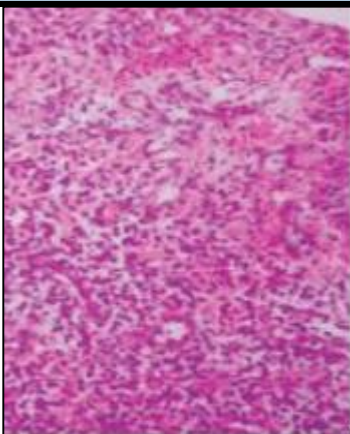

SPECIMEN

Left leg calf.

GROSS

1) Received 2.5x1.8cm greyish white tissue piece with skin.

Microscopy

- 1) Section examined shows Squamous lining epithelium with mild hyperkeratosis.
- 2) Dermis shows fibrocollaegnous tissue, glands, inflammatory cells with large number of small blood vessels.
- 3) No malignant and no granuloma seen.

Note : All biopsy specimen will be stored for 15 (fifteen)days, block and slides for 5(five) years only from the time of receipt at the laboratory. No request ,for any of the above ,will be entertained after the due date.

Reference

- i) Rosai and Ackerman's Surgical Pathology.
- ii) Modern Surgical Pathology.

Gulshan Yadav, MD
Consultant Pathologist