Patient Name Age/Sex	Mrs. SEELA 52/F	Client Name	R. B. Path Lab, Sohna	Specimen Received Specimen Type	27/03/2018 Tissue	
Patient ID	011803270210	<b>Client Code</b>	MolQ1756P	<b>Collection Date</b>	27/03/2018	
Specimen ID	MOLQ/B-230/18	Ref. Doctor		Report Date	03/04/2018	

## **SURGICAL PATHOLOGY REPORT**

# Uterus with cervix.

## **DIAGNOSIS**

## LEIOMYOMA.

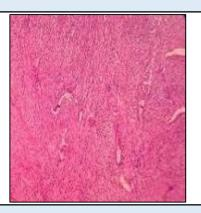

#### **SPECIMEN**

Uterus with cervix.

## **GROSS**

- 1) Received 12x8cm uterus with cervix.
- 2) Cut section shows 3x2.5cm large fibroid.

## Microscopy

- 1) Section examined shows small endometrial gland in proliferative phase.
- 2) Myometrium shows muscle bundle.
- 3) Cervix shows mononuclear inflammatory cell.
- 4) Fibroid shows interlacing muscle bundle.

**Note**: All biopsy specimen will be stored for 15 (fifteen)days, block and slides for 5(five) years only from the time of receipt at the laboratory. No request ,for any of the above ,will be entertained after the due date.

### Reference

- i) Rosai and Ackerman's Surgical Pathology.
- ii) Modern Surgical Pathology.

Report generated at MolQ Laboratory, Gurgaon

Gulshan Yadav, MD Consultant Pathologist