

Patient Name	Mrs. MONIKA	Client Name	Swami Amardev Hospital	Specimen Received	23/03/2018
Age/Sex	26/F	Client Code	MOLQ1510CM	Specimen Type	Tissue
Patient ID	011803230176	Ref. Doctor		Collection Date	23/03/2018
Specimen ID	MOLQ/B-218/18			Report Date	03/04/2018

SURGICAL PATHOLOGY REPORT

Endoscopy biopsy.

DIAGNOSIS

LEIOMYOMA.

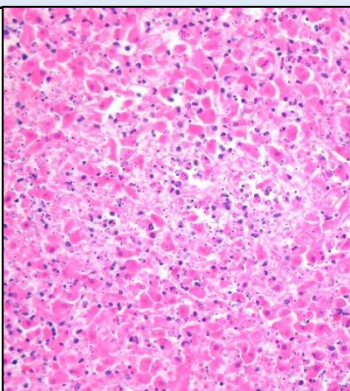

SPECIMEN

Endoscopy biopsy.

GROSS

- Received tiny tissue pieces.

Microscopy

- Section examined shows mucosal lining epithelium with columnar cells having round to oval nucleus with sub mucosal gland and mononuclear inflammatory cells.
- No granuloma and no malignant cell seen.

Note : All biopsy specimen will be stored for 15 (fifteen)days, block and slides for 5(five) years only from the time of receipt at the laboratory. No request ,for any of the above ,will be entertained after the due date.

Reference

- Rosai and Ackerman's Surgical Pathology.
- Modern Surgical Pathology.

Gulshan Yadav, MD
Consultant Pathologist