

<b>Patient Name</b>	Mr. RAM KUMAR	<b>Client Name</b>	Vedic Hospital	<b>Specimen Received</b>	19/03/2018
<b>Age/Sex</b>	71/M	<b>Client Code</b>	MolQ1492CM	<b>Specimen Type</b>	Tissue
<b>Patient ID</b>	011803190047	<b>Ref. Doctor</b>		<b>Collection Date</b>	19/03/2018
<b>Specimen ID</b>	MOLQ/B-206/18			<b>Report Date</b>	24/03/2018

## SURGICAL PATHOLOGY REPORT

### Gall bladder.

#### DIAGNOSIS

**CHOLECYSTITIS.**

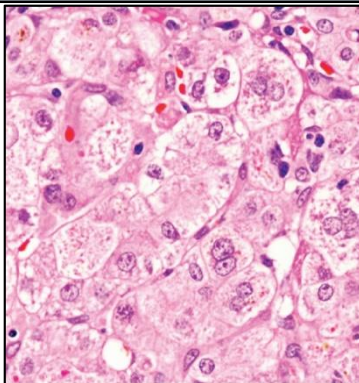

#### SPECIMEN

Gall bladder.

#### GROSS

1) Received 6.8x3.5cm long gall bladder.

#### Microscopy

1) Section examined shows ulcerative mucosa and Rokitansky-Aschoff sinuses with fibrocollagenous tissue.

**Note :** All biopsy specimen will be stored for 15 (fifteen) days, block and slides for 5 (five) years only from the time of receipt at the laboratory. No request, for any of the above, will be entertained after the due date.

#### Reference

- i) Rosai and Ackerman's Surgical Pathology.
- ii) Modern Surgical Pathology.

**Gulshan Yadav, MD**  
**Consultant Pathologist**