

Patient Name	Mrs. KASTURI	Client Name	Kamal Hospital and	Specimen Received	17/03/2018
Age/Sex	80/F	Client Name	Maternity Centre	Specimen Type	Tissue
Patient ID	011803170133	Client Code	MolQ1329CM	Collection Date	17/03/2018
Specimen ID	MOLQ/B-203/18	Ref. Doctor		Report Date	22/03/2018

SURGICAL PATHOLOGY REPORT

Gall bladder.

DIAGNOSIS

CHOLECYSTITIS.

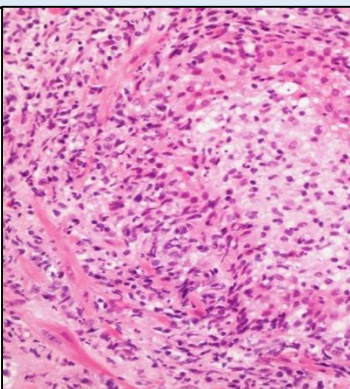

SPECIMEN

Gall bladder.

GROSS

- 1) Received 3x2cm greyish white tissue piece.
- 2) Already cut open (not whole specimen received)

Microscopy

- 1) Section examined shows ulcerative mucosa and rokitansky aschoff sinus with fibrocollagenous tissue.

Note : All biopsy specimen will be stored for 15 (fifteen)days, block and slides for 5(five) years only from the time of receipt at the laboratory. No request ,for any of the above ,will be entertained after the due date.

Reference

- i) Rosai and Ackerman's Surgical Pathology.
- ii) Modern Surgical Pathology.

Gulshan Yadav, MD
Consultant Pathologist