

<b>Patient Name</b>	Mr. BOLURAM	<b>Client Name</b>	Goyal Ultrasound &	<b>Specimen Received</b>	14/03/2018
<b>Age/Sex</b>	65/M	<b>Diagnostic Center</b>		<b>Specimen Type</b>	Tissue
<b>Patient ID</b>	011803140288	<b>Client Code</b>	MolQ1664P	<b>Collection Date</b>	14/03/2018
<b>Specimen ID</b>	MOLQ/B-194/18	<b>Ref. Doctor</b>		<b>Report Date</b>	17/03/2018

## SURGICAL PATHOLOGY REPORT

### Hernia.

#### DIAGNOSIS

**HERNIAL SAC CONFIRMED.**

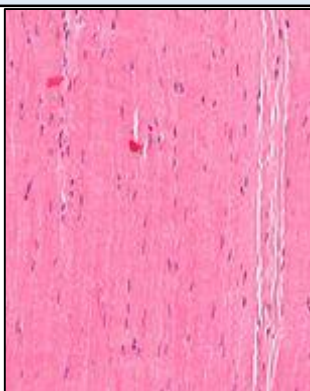

#### SPECIMEN

Hernia.

#### GROSS

1) Received 5x4cm greyish white tissue piece.

#### Microscopy

- 1) Section examined shows muscle bundle, fibrocollagenous tissue, blood vessels, mature adipose cells.
- 2) No malignant and no granuloma seen.

**Note :** All biopsy specimen will be stored for 15 (fifteen)days, block and slides for 5(five) years only from the time of receipt at the laboratory. No request ,for any of the above ,will be entertained after the due date.

#### Reference

- i) Rosai and Ackerman's Surgical Pathology.
- ii) Modern Surgical Pathology.

**Dr. Gulshan Yadav, MD**  
Consultant Pathologist