

Patient Name	Baby. PALAK	Client Name	Noble Diagnostic, Rohtak	Specimen Received	12/03/2018
Age/Sex	09/F	Client Code	MolQ1269CM	Specimen Type	Tissue
Patient ID	011803110261	Ref. Doctor		Collection Date	12/03/2018
Specimen ID	MOLQ/B-189/18			Report Date	17/03/2018

SURGICAL PATHOLOGY REPORT

Appendix.

DIAGNOSIS

ACUTE APPENDICITIS.

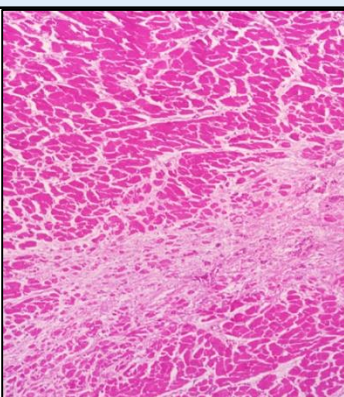

SPECIMEN

Appendix.

GROSS

1) Received 4x1.2cm tubular tissue piece.

Microscopy

- 1) Section examined shows lymphoid follicles with ulcerative mucosa.
- 2) Deeper tissue show inflammation tissue.

Note : All biopsy specimen will be stored for 15 (fifteen) days, block and slides for 5 (five) years only from the time of receipt at the laboratory. No request, for any of the above, will be entertained after the due date.

Reference

- i) Rosai and Ackerman's Surgical Pathology.
- ii) Modern Surgical Pathology.

A handwritten signature in black ink, appearing to read 'Gulshan', written over a white rectangular background.

**Dr. Gulshan Yadav, MD
Consultant Pathologist**