

Patient Name	Mr. SACHIN RASTOGI	Client Name	Dhanwantri X-Ray Lab	Specimen Received	10/03/2018
Age/Sex	40/M	Client Code	MOLQ1193CM	Specimen Type	Tissue
Patient ID	011803100117	Ref. Doctor		Collection Date	10/03/2018
Specimen ID	MOLQ/B-186/18			Report Date	14/03/2018

SURGICAL PATHOLOGY REPORT

Benign cystic lesion , Oral cavity.

DIAGNOSIS

BENIGN CYSTIC LESION.

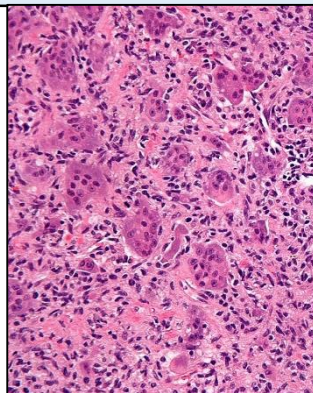

SPECIMEN

Oral cavity.

GROSS

1) Received 0.5x0.5cm tiny tissue piece.

Microscopy

- 1) Section examined shows Squamous lining epithelium with fibrocollagenous tissue and calcified areas.
- 2) No malignant cell seen.

Note : All biopsy specimen will be stored for 15 (fifteen)days, block and slides for 5(five) years only from the time of receipt at the laboratory. No request ,for any of the above ,will be entertained after the due date.

Reference

- i) Rosai and Ackerman's Surgical Pathology.
- ii) Modern Surgical Pathology.

Dr. Gulshan Yadav, MD
Consultant Pathologist