

<b>Patient Name</b>	Mr. BIRBAL MANDAL	<b>Client Name</b>	Ortho Plus Clinic	<b>Specimen Received</b>	07/03/2018
<b>Age/Sex</b>	36/M	<b>Client Code</b>	MolQ1750P	<b>Specimen Type</b>	Tissue
<b>Patient ID</b>	011803070277	<b>Ref. Doctor</b>		<b>Collection Date</b>	07/03/2018
<b>Specimen ID</b>	MOLQ/B-183/18			<b>Report Date</b>	13/03/2018

## SURGICAL PATHOLOGY REPORT

Forearm swelling.

### DIAGNOSIS

**BENIGN MESENCHYMAL LESION.**

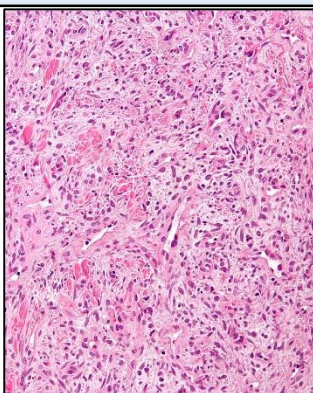

### SPECIMEN

Forearm swelling.

### GROSS

1) Received multiple greyish white tissue pieces 1x1cm.

### Microscopy

- 1) Section examined shows cells arranged in fascicalls having small round to oval nucleus with small blood vessels.
- 2) No malignant cell seen.

**Note :** All biopsy specimen will be stored for 15 (fifteen)days, block and slides for 5(five) years only from the time of receipt at the laboratory. No request ,for any of the above ,will be entertained after the due date.

### Reference

- i) Rosai and Ackerman's Surgical Pathology.
- ii) Modern Surgical Pathology.

**Dr. Gulshan Yadav, MD**  
Consultant Pathologist