

Patient Name	Mrs. PARUL DUTT SHARMA	Client Name	Dhanwantri X-Ray Lab	Specimen Received	24/02/2018
Age/Sex	45/F			Specimen Type	Tissue
Patient ID	011802240070	Client Code	MolQ1193CM	Collection Date	24/02/2018
Specimen ID	MOLQ/B-160/18	Ref. Doctor		Report Date	08/03/2018

SURGICAL PATHOLOGY REPORT

Buccal mucosa.

DIAGNOSIS

NON SPECIFIC INFLAMMATION.

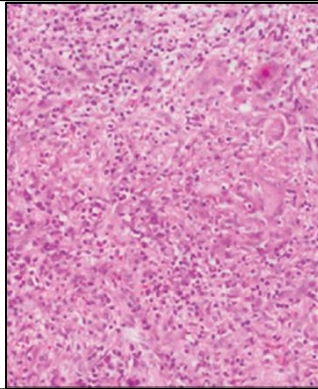

SPECIMEN

Buccal mucosa.

GROSS

1) Received multiple greyish white tissue pieces.

Microscopy

1. Section examined shows squamous lining epithelium heaving round to oval nucleus with inflammatory finiltrate.
2. No granuloma and no malignant cell seen.

Note : All biopsy specimen will be stored for 15 (fifteen)days, block and slides for 5(five) years only from the time of receipt at the laboratory. No request ,for any of the above ,will be entertained after the due date.

Reference

- i) Rosai and Ackerman's Surgical Pathology.
- ii) Modern Surgical Pathology.

A handwritten signature in black ink, appearing to read 'Gulshan', written over a white rectangular background.

Dr. Gulshan Yadav, MD
Consultant Pathologist