

<b>Patient Name</b>	Mrs. MAMTA	<b>Client Name</b>	Cygnus SuperSpeciality Hospital, Rewari	<b>Specimen Received</b>	23/02/2018
<b>Age/Sex</b>	43/F	<b>Client Code</b>	MolQ1687CM	<b>Specimen Type</b>	Tissue
<b>Patient ID</b>	011802230021	<b>Ref. Doctor</b>		<b>Collection Date</b>	23/02/2018
<b>Specimen ID</b>	MOLQ/B-157/18			<b>Report Date</b>	03/03/2018

## SURGICAL PATHOLOGY REPORT

**Uterus with cervix.**

### DIAGNOSIS

**LEIOMYOMA.**

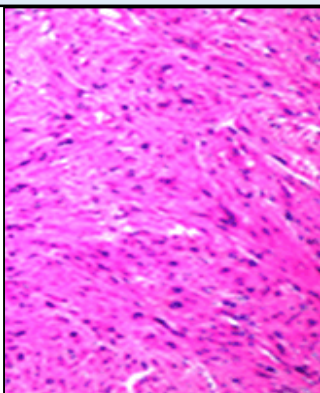

#### SPECIMEN

Uterus with cervix.

#### GROSS

- 1) Received 10x4.2cm uterus with cervix with unilateral adnexa.
- 2) Ovary size 3x3cm.
- 3) Cut section show fibroid size 3x2cm and 2x2cm.

#### Microscopy

- 1) Section examined shows small endometrial gland in proliferative phase.
- 2) Myometrium shows muscle bundle.
- 3) Cervix show mononuclear inflammatory cell.
- 4) Fibroid show interlacing muscle bundle.
- 5) Tube and ovary unremarkable.

**Note :** All biopsy specimen will be stored for 15 (fifteen)days, block and slides for 5(five) years only from the time of receipt at the laboratory. No request ,for any of the above ,will be entertained after the due date.

#### Reference

- i) Rosai and Ackerman's Surgical Pathology.
- ii) Modern Surgical Pathology.

**Dr. Gulshan Yadav, MD**  
Consultant Pathologist