

Patient Name	Mrs. SANTOSH	Client Name	Prakash Hospital	Specimen Received	21/02/2018
Age/Sex	35/F	Client Code	MolQ1672P	Specimen Type	Tissue
Patient ID	011802210183	Ref. Doctor		Collection Date	21/02/2018
Specimen ID	MOLQ/B-151/18			Report Date	03/03/2018

SURGICAL PATHOLOGY REPORT

Infected sebaceous cyst.

DIAGNOSIS

NON SPECIFIC INFLAMMATION.

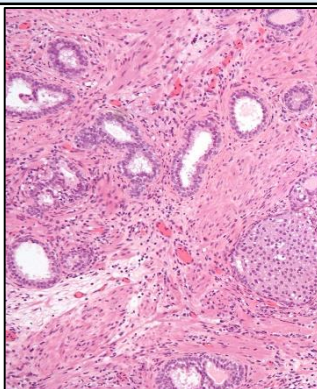

SPECIMEN

Infected sebaceous cyst.

GROSS

1) Received 4x5cm tissue piece with skin and fat.

Microscopy

1) Section examined shows fibrocollagenous tissue, mature adipose cell, blood vessels and inflammatory cell.

Note : All biopsy specimen will be stored for 15 (fifteen) days, block and slides for 5 (five) years only from the time of receipt at the laboratory. No request, for any of the above, will be entertained after the due date.

Reference

- i) Rosai and Ackerman's Surgical Pathology.
- ii) Modern Surgical Pathology.

**Dr. Gulshan Yadav, MD
Consultant Pathologist**