

Patient Name	Mr. SATISH KUMAR	Client Name	Noble Diagnostic, Rohtak	Specimen Received	21/02/2018
Age/Sex	31/M			Specimen Type	Tissue
Patient ID	011802210040	Client Code	MolQ1690CM	Collection Date	21/02/2018
Specimen ID	MOLQ/B-149/18	Ref. Doctor		Report Date	24/02/2018

SURGICAL PATHOLOGY REPORT

Gall bladder.

DIAGNOSIS

CHOLECYSTITIS WITH CHOLELITHIASIS.

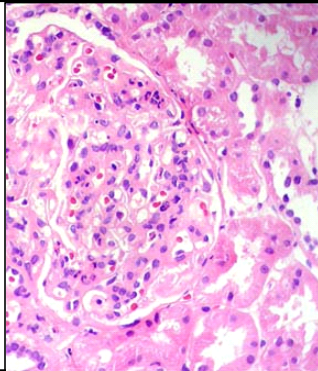

SPECIMEN

Gall bladder.

GROSS

1) Received 7x1.8cm long gall bladder with stone.

Microscopy

1) Section examined shows ulcerative mucosa and Rokitansky-Aschoff sinuses with fibrocollagenous tissue.

Note : All biopsy specimen will be stored for 15 (fifteen) days, block and slides for 5 (five) years only from the time of receipt at the laboratory. No request, for any of the above, will be entertained after the due date.

Reference

- i) Rosai and Ackerman's Surgical Pathology.
- ii) Modern Surgical Pathology.

Dr. Gulshan Yadav, MD
Consultant Pathologist