

Patient Name	Mr. RAHUL YADAV	Client Name	Star Hospital	Specimen Received	21/02/2018
Age/Sex	19/M			Specimen Type	Tissue
Patient ID	011802210197	Client Code	MolQ1269CM	Collection Date	21/02/2018
Specimen ID	MOLQ/B-80/18	Ref. Doctor		Report Date	24/02/2018

SURGICAL PATHOLOGY REPORT

Sinus.

DIAGNOSIS

CYST WITH MILD INFLAMMATION.

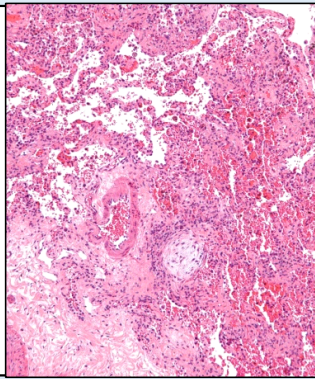

SPECIMEN

Sinus.

GROSS

1) Received 1x1cm greyish white tissue piece.

Microscopy

- 1) Section examined shows mucosal lining epithelium having columnar cells with small round to oval nucleus, Fibrocollagenous stroma, mononuclear inflammatory cell.
- 2) No malignant cell and no granuloma seen.

Note : All biopsy specimen will be stored for 15 (fifteen) days, block and slides for 5 (five) years only from the time of receipt at the laboratory. No request, for any of the above, will be entertained after the due date.

Reference

- i) Rosai and Ackerman's Surgical Pathology.
- ii) Modern Surgical Pathology.

Dr. Gulshan Yadav, MD
Consultant Pathologist