

<b>Patient Name</b>	Mrs. KAMLA DEVI	<b>Client Name</b>	Noble Diagnostic, Rohtak	<b>Specimen Received</b>	17/02/2018
<b>Age/Sex</b>	65/F			<b>Specimen Type</b>	Tissue
<b>Patient ID</b>	011802170237	<b>Client Code</b>	MolQ1690CM	<b>Collection Date</b>	17/02/2018
<b>Specimen ID</b>	MOLQ/B-137/18	<b>Ref. Doctor</b>		<b>Report Date</b>	23/02/2018

## SURGICAL PATHOLOGY REPORT

### Appendix.

#### DIAGNOSIS

**ACUTE APPENDICITIS.**

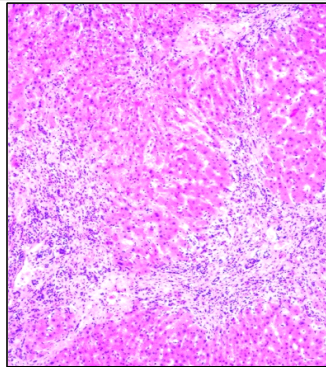

#### SPECIMEN

Appendix.

#### GROSS

1) Received 3x1cm tissue piece.

#### Microscopy

- 1) Section examined shows lymphoid follicles with ulcerative mucosa.
- 2) Deeper tissue show inflammatory tissue.

**Note :** All biopsy specimen will be stored for 15 (fifteen) days, block and slides for 5 (five) years only from the time of receipt at the laboratory. No request, for any of the above, will be entertained after the due date.

#### Reference

- i) Rosai and Ackerman's Surgical Pathology.
- ii) Modern Surgical Pathology.

**Dr. Gulshan Yadav, MD**  
Consultant Pathologist

*Report generated at MolQ Laboratory, Gurgaon*