

Patient	Mr. RAMESH	Client Name	R. B. Path Lab, Sohna	Specimen Received	16/02/2018
Age/Sex	18/M			Specimen Type	Tissue
Patient ID	011802160146	Client Code	MolQ1756P	Collection Date	16/02/2018
Specimen ID	MOLQ/B-129/18	Ref. Doctor		Report Date	22/02/2018

SURGICAL PATHOLOGY REPORT

Swelling on foot.

DIAGNOSIS

BENIGN HYPERKERATOTIC LESION WITH NON SPECIFIC INFLAMMATION.

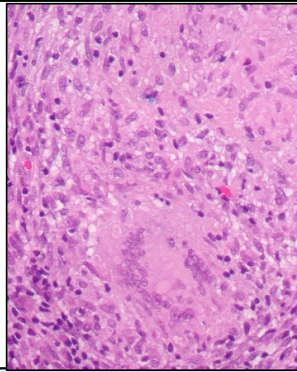

SPECIMEN

Swelling on foot.

GROSS

1) Received tiny tissue pieces.

Microscopy

- 1) Section examined shows Squamous lining epithelium with round nucleus with hyperkeratosis with parakeratosis.
- 2) Deeper tissue show fibrocollagenous tissue with blood vessels and inflammatory cell.
- 3) No malignant and no granuloma seen.

Note : All biopsy specimen will be stored for 15 (fifteen)days, block and slides for 5(five) years only from the time of receipt at the laboratory. No request ,for any of the above ,will be entertained after the due date.

Reference

- i) Rosai and Ackerman's Surgical Pathology.
- ii) Modern Surgical Pathology.

**Dr. Gulshan Yadav, MD
Consultant Pathologist**

Report generated at MolQ Laboratory, Gurgaon