

Patient Name	Mrs. PARMILA	Client Name	Ubuntu Health Solutions	Specimen Received	14/02/2018
Age/Sex	37/F		Pvt. Ltd	Specimen Type	Tissue
Patient ID	011802140199	Client Code	MolQ1517CM	Collection Date	14/02/2018
Specimen ID	MOLQ/B-128/18	Ref. Doctor		Report Date	22/02/2018

SURGICAL PATHOLOGY REPORT

Stomach biopsy.

DIAGNOSIS

NON SPECIFIC INFLAMMATION.

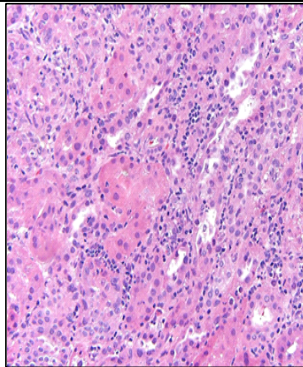

SPECIMEN

Stomach biopsy.

GROSS

1) Received very tiny tissue pieces.

Microscopy

- 1) Section examined shows mucosa lining epithelial having round to oval nucleus.
- 2) Sub mucosa show gland and blood vessels.

Note : All biopsy specimen will be stored for 15 (fifteen)days, block and slides for 5(five) years only from the time of receipt at the laboratory. No request ,for any of the above ,will be entertained after the due date.

Reference

- i) Rosai and Ackerman's Surgical Pathology.
- ii) Modern Surgical Pathology.

A handwritten signature in black ink, appearing to read 'Gulshan', written over a light blue rectangular background.

**Dr. Gulshan Yadav, MD
Consultant Pathologist**