

Patient Name	Mrs. MEENA	Client Name	Vedic Hospital	Specimen Received	13/02/2018
Age/Sex	35/F			Specimen Type	Tissue
Patient ID	011802130071	Client Code	MolQ1492CM	Collection Date	13/02/2018
Specimen ID	MOLQ/B-124/18	Ref. Doctor		Report Date	21/02/2018

SURGICAL PATHOLOGY REPORT

Gall Bladder.

DIAGNOSIS

CHOLECYSTITIS WITH CHOLELITHIASIS.

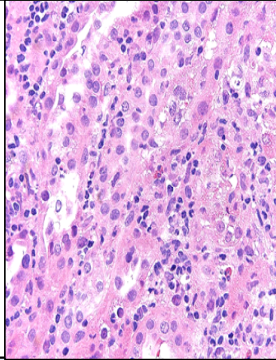

SPECIMEN:

Gall Bladder.

GROSS:

- Received 6.5x2cm long gall bladder already cut open with stone.

Microscopy

- Section examined shows ulcerative mucosa and Rokitansky-Aschoff sinuses with fibrocollagenous tissue.

Note : All biopsy specimen will be stored for 15 (fifteen) days, block and slides for 5 (five) years only from the time of receipt at the laboratory. No request, for any of the above, will be entertained after the due date.

Reference

- Rosai and Ackerman's Surgical Pathology.
- Modern Surgical Pathology.

Gulshan Yadav, MD
Consultant Pathologist