

Patient Name	Mr. BUDH RAM	Client Name	North Delhi Diagnostic	Specimen Received	03/02/2018
Age/Sex	65/M			Specimen Type	Tissue
Patient ID	011802030143	Client Code	MolQ1219P	Collection Date	03/02/2018
Specimen ID	MOLQ/B-97/18	Ref. Doctor		Report Date	16/02/2018

SURGICAL PATHOLOGY REPORT

Intra abdominal wall.

DIAGNOSIS

ADENOCARCINOMA.

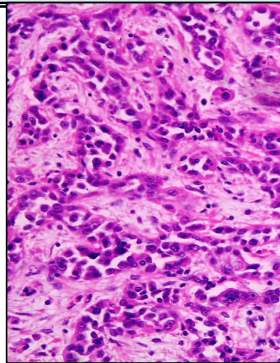

SPECIMEN:

Intra abdominal wall.

GROSS:

1) Received 4x5cm greyish white tissue piece .

Microscopy

1) Section examined shows cells arranged in glandular pattern having atypical round to oval vesicular nucleus with anisonucleosis surrounded by fibrocollagenous tissue.

Note : All biopsy specimen will be stored for 15 (fifteen)days, block and slides for 5(five) years only from the time of receipt at the laboratory. No request ,for any of the above ,will be entertained after the due date.

Reference

- i) Rosai and Ackerman's Surgical Pathology.
- ii) Modern Surgical Pathology.

Gulshan Yadav, MD
Consultant Pathologist