

Patient Name	Mrs. MANJEETA	Client Name	Noble Diagnostic, Rohtak	Specimen Received	07/02/2018
Age/Sex	36/F	Client Code	MolQ1690CM	Specimen Type	Tissue
Patient ID	011802070243	Ref. Doctor		Collection Date	07/02/2018
Specimen ID	MOLQ/B-108/18			Report Date	10/02/2018

SURGICAL PATHOLOGY REPORT

Leiomyoma , Fibroid.

DIAGNOSIS

LEIOMYOMA.

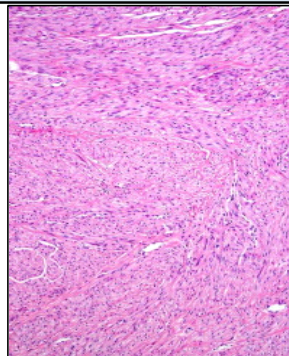

SPECIMEN:

Fibroid.

GROSS:

- 1) Received 4x4.2cm greyish white well encapsulated tissue piece.

Microscopy

- 1) Section examined shows fibroid show interlacing muscle bundle.
- 2) No granuloma and no malignant cell seen.

Note : All biopsy specimen will be stored for 15 (fifteen)days, block and slides for 5(five) years only from the time of receipt at the laboratory. No request ,for any of the above ,will be entertained after the due date.

Reference

- i) Rosai and Ackerman's Surgical Pathology.
- ii) Modern Surgical Pathology.

Gulshan Yadav, MD
Consultant Pathologist