

Patient Name	Mrs. DEVO SHREE BANIK	Client Name	Star Hospital	Specimen Received	07/02/2018
Age/Sex	24/F			Specimen Type	Tissue
Patient ID	011802070237	Client Code	Star Hospital	Collection Date	07/02/2018
Specimen ID	MOLQ/B-107/18	Ref. Doctor		Report Date	10/02/2018

SURGICAL PATHOLOGY REPORT

Pilonidal sinus.

DIAGNOSIS

NON SPECIFIC INFLAMMATION.

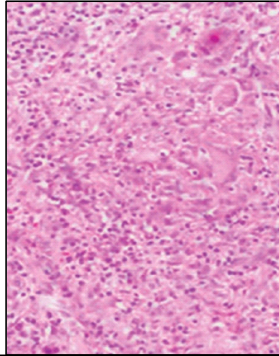

SPECIMEN:

Pilonidal sinus.

GROSS:

1) Received three tissue piece 4x3cm and 2x2cm greyish white.

Microscopy

- 1) Section examined shows Squamous lining epithelium with fibrocollagenous tissue, blood vessels, inflammatory cell.
- 2) No malignant and no granuloma seen.

Note : All biopsy specimen will be stored for 15 (fifteen)days, block and slides for 5(five) years only from the time of receipt at the laboratory. No request ,for any of the above ,will be entertained after the due date.

Reference

- i) Rosai and Ackerman's Surgical Pathology.
- ii) Modern Surgical Pathology.

A handwritten signature in black ink, appearing to read 'Gulshan', written over a light blue rectangular background.

Dr. Gulshan Yadav, MD
Consultant Pathologist