

<b>Patient Name</b>	Mr. DHARAMVEER	<b>Client Name</b>	Ortho Plus Clinic	<b>Specimen Received</b>	05/02/2018
<b>Age/Sex</b>	50/M			<b>Specimen Type</b>	Tissue
<b>Patient ID</b>	011802050223	<b>Client Code</b>	MolQ1750P	<b>Collection Date</b>	05/02/2018
<b>Specimen ID</b>	MOLQ/B-104/18	<b>Ref. Doctor</b>		<b>Report Date</b>	10/02/2018

## SURGICAL PATHOLOGY REPORT

### Inflammatory cystic lesion , Wrist.

#### DIAGNOSIS

**INFLAMMATORY CYSTIC LESION.**

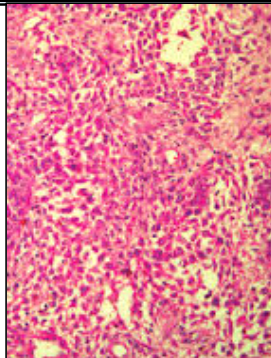

#### **SPECIMEN:**

Wrist.

#### **GROSS:**

1) Received fatty tissue.

#### **Microscopy**

- 1) Section examined shows inflammatory cells Chondromyxoid material.
- 2) Section also show fibrocollagenous tissue.
- 3) No malignant and no granuloma seen.

**Note :** All biopsy specimen will be stored for 15 (fifteen)days, block and slides for 5(five) years only from the time of receipt at the laboratory. No request ,for any of the above ,will be entertained after the due date.

#### **Reference**

- i) Rosai and Ackerman's Surgical Pathology.
- ii) Modern Surgical Pathology.

A handwritten signature in black ink, appearing to read 'Gulshan'.

**Dr. Gulshan Yadav, MD**  
**Consultant Pathologist**