

Patient Name	Mrs. BABITA	Client Name	Uttam Diagnostics, Agra	Specimen Received	31/01/2018
Age/Sex	22/F			Specimen Type	Tissue
Patient ID	011801310200	Client Code	MolQ1359CM	Collection Date	31/01/2018
Specimen ID	MOLQ/B-89/18	Ref. Doctor		Report Date	07/02/2018

SURGICAL PATHOLOGY REPORT

Benign fibro osseous lesion , Oral cavity lesion.

DIAGNOSIS

BENIGN FIBRO OSSEOUS LESION.



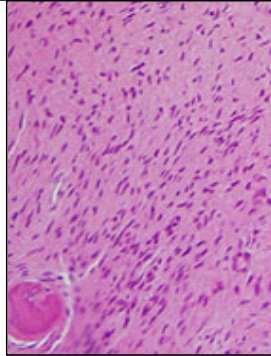

SPECIMEN:

Oral cavity lesion.

GROSS:

1) Received 1x1cm greyish white tissue piece.

Microscopy

- 1) Section examined shows fibrocollagenous tissue, calcified areas .
- 2) Cell show large round to oval nucleus.
- 3) No granuloma seen.

Note : All biopsy specimen will be stored for 15 (fifteen)days, block and slides for 5(five) years only from the time of receipt at the laboratory. No request ,for any of the above ,will be entertained after the due date.

Reference

- i) Rosai and Ackerman's Surgical Pathology.
- ii) Modern Surgical Pathology.

Dr. Gulshan Yadav, MD
Consultant Pathologist