

<b>Patient Name</b>	Mr. SANJAY KUMAR	<b>Client Name</b>	Star Hospital	<b>Specimen Received</b>	26/01/2018
<b>Age/Sex</b>	34/M	<b>Client Code</b>	MolQ1255CM	<b>Specimen Type</b>	Tissue
<b>Patient ID</b>	011801260109	<b>Ref. Doctor</b>		<b>Collection Date</b>	26/01/2018
<b>Specimen ID</b>	MOLQ/B-74/18			<b>Report Date</b>	31/01/2018

## SURGICAL PATHOLOGY REPORT

### Infected Sebaceous cyst , Infected Sebaceous cyst.

#### DIAGNOSIS

**INFECTED SEBACEOUS CYST.**



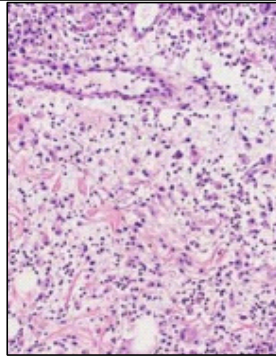

#### **SPECIMEN:**

Infected Sebaceous cyst.

#### **GROSS:**

1) Received 3x2cm cystic tissue piece.

#### **Microscopy**

- 1) Section examined shows squamous lining epithelium having round to oval nucleus with keratin flakes and inflammatory cell.
- 2) No granuloma and no malignant cell seen.

**Note :** All biopsy specimen will be stored for 15 (fifteen)days, block and slides for 5(five) years only from the time of receipt at the laboratory. No request ,for any of the above ,will be entertained after the due date.

#### **Reference**

- i) Rosai and Ackerman's Surgical Pathology.
- ii) Modern Surgical Pathology.

**Gulshan Yadav, MD**  
Consultant Pathologist