



CITY HOSPITAL



Main Bazar, Samaypur, Delhi - 110042

Ph. : 91-11-27831988, 9911357356

Regd.No. DLNWD#0243R-II

Dr.Sanjna Jain
MBBS, DNB, Obs & Gyn.
P. G. Diploma USG

Dr.Dinesh Modi
MBBS, MS,
Gen. Surgeon

Date: 29-01-2018

Name: Suman

Sex: Female

Ultrasound Obstetrics (NT/ NB Scan)

Uterus is gravid & shows a single, regular & well defined intra-uterine gestation sac.

Cardiac activity is visualized at the time of scan.

Decidual reaction is good and regular. No associated bleed is seen.

Internal os was closed at the time of examination.

Fetal parameters:

CRL - 5.01cms

GA 11 wks 05 days

EDD- 15.08.2018

Nuchal Thickness : 2.4 mm.

Nasal bone visualized normal.

IMPRESSION:

Single live intrauterine fetus of approximately 11 wks 05 days gestational age.

Co relate cynically N.B Detection of fetal anomalies depend on gestational age, fetal position, adequacy of liquor and other variables at the time of examination. Hence all fetal anomalies may not be detected on a single scan.

I hereby declare that I have not disclosed the sex of the fetus to patient or her attendants.

सुमान की एच
F24

Height 5.3
weight 54.44.

LM 6/11/2017

MO 9560412553

D.O.B.

3/8/1997

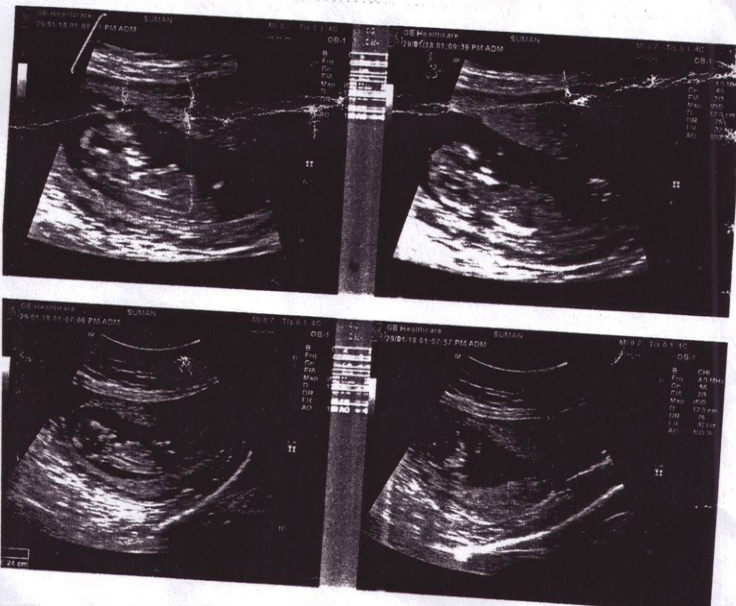

Sanjna Jain