l	Patient Name	Mrs. AMBIKA W/O KASAR	Client Name	Health Medicos, Rohtak	Specimen Received	24/01/2018
l	Age/Sex	30/F			Specimen Type	Tissue
l	Patient ID	011801240223	Client Code	MolQ1394CM	Collection Date	24/01/2018
l	Specimen ID	MOLQ/B-70/18	Ref. Doctor		Report Date	27/01/2018

SURGICAL PATHOLOGY REPORT

Proliferative phase, Endometrium biopsy.

DIAGNOSIS

PROLIFERATIVE PHASE.

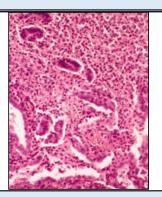

SPECIMEN:

Endometrium biopsy.

GROSS:

1) Received multiple greyish white tissue piece.

Microscopy

- 1) Section examined shows small endometrial gland having round nucleus.
- 2) Stroma show mononuclear inflammatory cell.
- 3) No granuloma and no malignant cell seen.
- 4) AFB :- AFB not seen.

Note: All biopsy specimen will be stored for 15 (fifteen)days, block and slides for 5(five) years only from the time of receipt at the laboratory. No request ,for any of the above ,will be entertained after the due date.

Reference

- i) Rosai and Ackerman's Surgical Pathology.
- ii) Modern Surgical Pathology.

Report generated at MolQ Laboratory, Gurgaon

Gulshan Yadav, MD Consultant Pathologist