

Patient Name	Master. SUSHANT	Client Name	Civil Hospital-P	Specimen Received	23/01/2018
Age/Sex	14/M			Specimen Type	Tissue
Patient ID	011801230051	Client Code	MolQ1681P	Collection Date	23/01/2018
Specimen ID	MOLQ/B-66/18	Ref. Doctor		Report Date	27/01/2018

SURGICAL PATHOLOGY REPORT

Benign calcified tissue , Post aural cyst.

DIAGNOSIS

BENIGN CALCIFIED TISSUE.

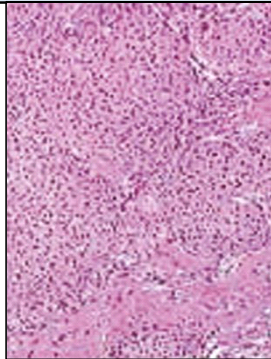

SPECIMEN:

Post aural cyst.

GROSS:

1) Received 1x1cm greyish white tissue piece.

Microscopy

- 1) Section examined shows Squamous lining epithelium.
- 2) Deeper tissue shows fibrocollagenous tissue, glands, blood vessels, calcified areas.
- 3) No granuloma and no malignant cell seen.

Note : All biopsy specimen will be stored for 15 (fifteen)days, block and slides for 5(five) years only from the time of receipt at the laboratory. No request ,for any of the above ,will be entertained after the due date.

Reference

- i) Rosai and Ackerman's Surgical Pathology.
- ii) Modern Surgical Pathology.

A handwritten signature in black ink, appearing to read 'Gulshan', written over a light blue rectangular background.

**Gulshan Yadav, MD
Consultant Pathologist**