

Patient Name	Mr. JAGDISH KLUMAR	Client Name	Noble Diagnostic, Rohtak	Specimen Received	22/01/2018
Age/Sex	51/F	Client Code	MolQ1690CM	Specimen Type	Tissue
Patient ID	011801220207	Ref. Doctor		Collection Date	22/01/2018
Specimen ID	MOLQ/B-64/18			Report Date	27/01/2018

SURGICAL PATHOLOGY REPORT

Lipoma , Lipoma.

DIAGNOSIS

LIPOMA.

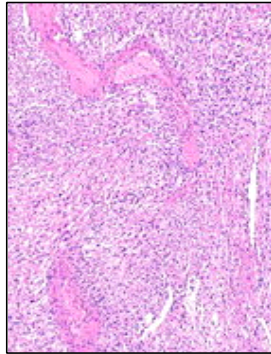

SPECIMEN:

Lipoma.

GROSS:

1) Received 12x13cm long yellowish tissue piece.

Microscopy

- 1) Section examined shows mature adipose cell with fibrocollagenous tissue.
- 2) No granuloma and no malignant cell seen.

Note : All biopsy specimen will be stored for 15 (fifteen)days, block and slides for 5(five) years only from the time of receipt at the laboratory. No request ,for any of the above ,will be entertained after the due date.

Reference

- i) Rosai and Ackerman's Surgical Pathology.
- ii) Modern Surgical Pathology.

Gulshan Yadav, MD
Consultant Pathologist