

Patient Name	Mr. ISHU	Client Name	Prakash Hospital	Specimen Received	16/01/2018
Age/Sex	16/M			Specimen Type	Tissue
Patient ID	011801160161	Client Code	MolQ1672P	Collection Date	16/01/2018
Specimen ID	MOLQ/B-50/18	Ref. Doctor		Report Date	25/01/2018

SURGICAL PATHOLOGY REPORT

Granulation tissue , Left ankle.

DIAGNOSIS

GRANULATION TISSUE.

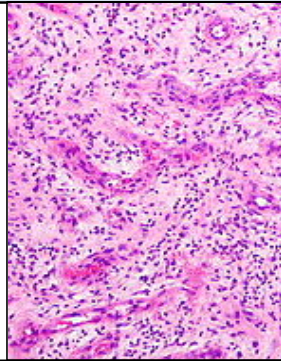

SPECIMEN:

Left ankle.

GROSS:

1) Received 1x1cm greyish white tissue piece.

Microscopy

- 1) Section examined shows fibrocollagenous tissue, large number of blood vessel, and mature adipose cells and glands with inflammatory cells.
- 2) No granuloma seen.

Note : All biopsy specimen will be stored for 15 (fifteen)days, block and slides for 5(five) years only from the time of receipt at the laboratory. No request ,for any of the above ,will be entertained after the due date.

Reference

- i) Rosai and Ackerman's Surgical Pathology.
- ii) Modern Surgical Pathology.

Gulshan Yadav, MD
Consultant Pathologist