

Patient Name	Mrs. SUNITA	Client Name	Lifeaid Wellness Centre	Specimen Received	18/01/2018
Age/Sex	40/F	Client Code	MolQ1476CM	Specimen Type	Tissue
Patient ID	011801180048	Ref. Doctor		Collection Date	18/01/2018
Specimen ID	MOLQ/B-56/18			Report Date	21/01/2018

SURGICAL PATHOLOGY REPORT

Proliferative phase , Endometrial tissue.

DIAGNOSIS

PROLIFERATIVE PHASE.

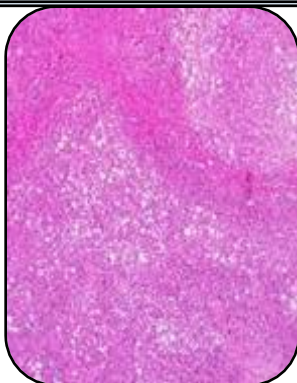

SPECIMEN:

Endometrial tissue.

GROSS:

1) Received multiple greyish white tissue piece.

Microscopy

1) Section examined shows small endometrial gland having cuboidal lining epithelium and stroma show mononuclear inflammatory cell.

Note : All biopsy specimen will be stored for 15 (fifteen)days, block and slides for 5(five) years only from the time of receipt at the laboratory. No request ,for any of the above ,will be entertained after the due date.

Reference

- i) Rosai and Ackerman's Surgical Pathology.
- ii) Modern Surgical Pathology.

A handwritten signature in black ink, appearing to read 'Gulshan', written over a light blue rectangular background.

Gulshan Yadav, MD
Consultant Pathologist