

Patient Name	Mr. KAPIL DEV	Client Name	Dhanwantri X-Ray Lab	Specimen Received	17/01/2018
Age/Sex	64/M	Client Code	MOLQ1193CM	Specimen Type	Tissue
Patient ID	011801170058	Ref. Doctor		Collection Date	17/01/2018
Specimen ID	MOLQ/B-52/18			Report Date	20/01/2018

SURGICAL PATHOLOGY REPORT

Pyogenic granuloma , Oral cavity.

DIAGNOSIS

PYOGENIC GRANULOMA.

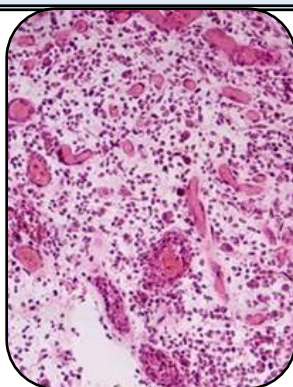

SPECIMEN:

Oral cavity.

GROSS:

1) Received multiple greyish white tissue pieces.

Microscopy

- 1) Section examined shows fibrocollagenous tissue squamous epithelial cell.
- 2) Deeper tissue shows fibrocollagenous tissue, blood vessel.
- 3) No granuloma and no malignant cell seen.

Note : All biopsy specimen will be stored for 15 (fifteen)days, block and slides for 5(five) years only from the time of receipt at the laboratory. No request ,for any of the above ,will be entertained after the due date.

Reference

- i) Rosai and Ackerman's Surgical Pathology.
- ii) Modern Surgical Pathology.

Gulshan Yadav, MD
Consultant Pathologist