

<b>Patient Name</b>	Mrs. NAINI	<b>Client Name</b>	Accurate Path (C), Agra	<b>Specimen Received</b>	12/01/2018
<b>Age/Sex</b>	46/F	<b>Client Code</b>	MolQ1671CM	<b>Specimen Type</b>	Tissue
<b>Patient ID</b>	011801120216	<b>Ref. Doctor</b>		<b>Collection Date</b>	12/01/2018
<b>Specimen ID</b>	MOLQ/B-40/18			<b>Report Date</b>	20/01/2018

## SURGICAL PATHOLOGY REPORT

Swelling right back of lower jaw.

### DIAGNOSIS

**Dantigerous cyst.**

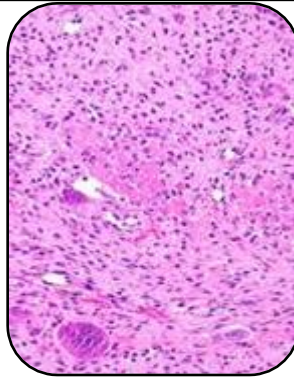

#### SPECIMEN:

Swelling right back of lower jaw.

#### GROSS:

1) Received multiple greyish white tissue pieces.

#### Microscopy

- 1) Section examined shows fibrocollagenous tissue, blood vessel and calcified area.
- 2) No granuloma and no malignant cell seen.

**Note :** All biopsy specimen will be stored for 15 (fifteen)days, block and slides for 5(five) years only from the time of receipt at the laboratory. No request ,for any of the above ,will be entertained after the due date.

#### Reference

- i) Rosai and Ackerman's Surgical Pathology.
- ii) Modern Surgical Pathology.

**Gulshan Yadav, MD**  
Consultant Pathologist