

Patient Name	Mrs. ARCHNA	Client Name	Lalita Memorial Hospital	Specimen Received	08/01/2018
Age/Sex	23/F		Pvt. Ltd. (Rewari)	Specimen Type	Tissue
Patient ID	011801080221	Client Code	MolQ1652P	Collection Date	08/01/2018
Specimen ID	MOLQ/B-25/18	Ref. Doctor		Report Date	15/01/2018

SURGICAL PATHOLOGY REPORT

Vesicular mole (Partial) , D & C curetting.

DIAGNOSIS

VESICULAR MOLE (PARTIAL)

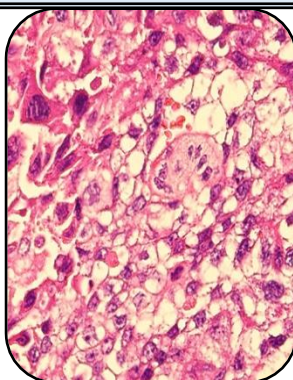

SPECIMEN:

D & C curetting.

GROSS:

1) Received multiple greyish white tissue pieces.

Microscopy

1) Section examined shows trophoblastic cell with hydropic changes, decidual cell, blood clot.

Note : All biopsy specimen will be stored for 15 (fifteen)days, block and slides for 5(five) years only from the time of receipt at the laboratory. No request ,for any of the above ,will be entertained after the due date.

Reference

- i) Rosai and Ackerman's Surgical Pathology.
- ii) Modern Surgical Pathology.

Gulshan Yadav, MD
Consultant Pathologist