

Patient Name	Mrs. DEEPIKA	Client Name	Civil Hospital-P	Specimen Received	04/01/2018
Age/Sex	26/F	Client Code	MolQ1681P	Specimen Type	Tissue
Patient ID	011801040096	Ref. Doctor		Collection Date	04/01/2018
Specimen ID	MOLQ/B-09/18			Report Date	11/01/2018

SURGICAL PATHOLOGY REPORT

Leiomyoma , Fibroid.

DIAGNOSIS

LEIOMYOMA.

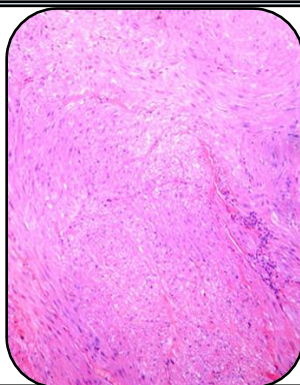

SPECIMEN:

Fibroid.

GROSS:

1) Received 4x5cm greyish white tissue piece.

Microscopy

- 1) Section examined shows interlacing muscle bundle having oval nucleus.
- 2) No malignant cell.

Note : All biopsy specimen will be stored for 15 (fifteen)days, block and slides for 5(five) years only from the time of receipt at the laboratory. No request ,for any of the above ,will be entertained after the due date.

Reference

- i) Rosai and Ackerman's Surgical Pathology.
- ii) Modern Surgical Pathology.

Gulshan Yadav, MD
Consultant Pathologist