

<b>Patient Name</b>	Mrs. MANJULA DEVI	<b>Client Name</b>	Uttam Diagnostics, Agra	<b>Specimen Received</b>	05/01/2018
<b>Age/Sex</b>	36/F	<b>Client Code</b>	MolQ1359CM	<b>Specimen Type</b>	Tissue
<b>Patient ID</b>	011801050006	<b>Ref. Doctor</b>		<b>Collection Date</b>	05/01/2018
<b>Specimen ID</b>	MOLQ/B-12/18			<b>Report Date</b>	10/01/2018

## SURGICAL PATHOLOGY REPORT

### Leiomyoma , Fibroid.

#### DIAGNOSIS

**LEIOMYOMA.**

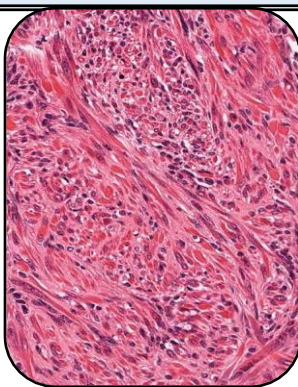

#### SPECIMEN:

Fibroid.

#### GROSS:

- 1) Received 7x5cm and 1x2cm greyish white an capsulate tissue.

#### Microscopy

- 1) Section examined shows interlacing muscle bundle having oval nucleus.
- 2) No malignant cell seen.

**Note :** All biopsy specimen will be stored for 15 (fifteen)days, block and slides for 5(five) years only from the time of receipt at the laboratory. No request ,for any of the above ,will be entertained after the due date.

#### Reference

- i) Rosai and Ackerman's Surgical Pathology.
- ii) Modern Surgical Pathology.

**Gulshan Yadav, MD**  
Consultant Pathologist