

<b>Patient Name</b>	Mrs. POONAM	<b>Client Name</b>	Noble Diagnostic, Rohtak	<b>Specimen Received</b>	04/01/2018
<b>Age/Sex</b>	35/F	<b>Client Code</b>	MolQ1690CM	<b>Specimen Type</b>	Tissue
<b>Patient ID</b>	011801040185	<b>Ref. Doctor</b>		<b>Collection Date</b>	04/01/2018
<b>Specimen ID</b>	MOLQ/B-12/18			<b>Report Date</b>	10/01/2018

## SURGICAL PATHOLOGY REPORT

Disc tissue confirmed , Excised disc

### DIAGNOSIS

**DISC TISSUE CONFIRMED.**

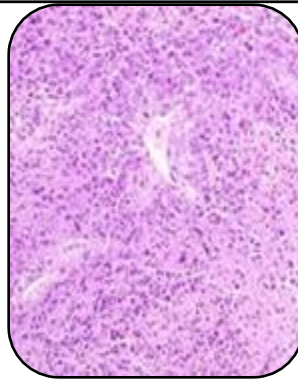

#### SPECIMEN:

Excised disc.

#### GROSS:

1) Received 4x1.8cm greyish white tissue piece.

#### Microscopy

- 1) Section examined shows fibrocollagenous tissue, cartilage, nerve bundle.
- 2) No granuloma and no malignant cell seen.

**Note :** All biopsy specimen will be stored for 15 (fifteen)days, block and slides for 5(five) years only from the time of receipt at the laboratory. No request ,for any of the above ,will be entertained after the due date.

#### Reference

- i) Rosai and Ackerman's Surgical Pathology.
- ii) Modern Surgical Pathology.

**Gulshan Yadav, MD**  
Consultant Pathologist