

Patient Name	Mr. MADAN PAL	Client Name	Noble Diagnostic, Rohtak	Specimen Received	04/01/2018
Age/Sex	50/M	Client Code	MolQ1690CM	Specimen Type	Tissue
Patient ID	011801040184	Ref. Doctor		Collection Date	04/01/2018
Specimen ID	MOLQ/B-11/18			Report Date	10/01/2018

SURGICAL PATHOLOGY REPORT

Cholecystitis with cholelithiasis , Gall bladder.

DIAGNOSIS

CHOLECYSTITIS WITH CHOLELITHIASIS.

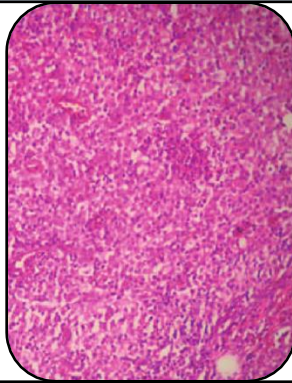

SPECIMEN:

Gall bladder .

GROSS:

1) Received 2 tissue piece 1x1cm.

Microscopy

1) Section examined shows ulcerative mucosa and rokitansky aschoff sinus with fibrocollagenous tissue.

Note : All biopsy specimen will be stored for 15 (fifteen)days, block and slides for 5(five) years only from the time of receipt at the laboratory. No request ,for any of the above ,will be entertained after the due date.

Reference

- i) Rosai and Ackerman's Surgical Pathology.
- ii) Modern Surgical Pathology.

A handwritten signature in black ink, appearing to read 'Gulshan', written over a light blue rectangular background.

Gulshan Yadav, MD
Consultant Pathologist