

| | | | | | |
|---------------------|----------------|--------------------|------------------|--------------------------|------------|
| Patient Name | Mast. VEENIT | Client Name | Prakash Hospital | Specimen Received | 28/12/2017 |
| Age/Sex | 07/M | Client Code | MolQ1672P | Specimen Type | Tissue |
| Patient ID | 011712280145 | Ref. Doctor | | Collection Date | 28/12/2017 |
| Specimen ID | MOLQ/B-1067/17 | | | Report Date | 07/01/2018 |

SURGICAL PATHOLOGY REPORT

Tonsil.

DIAGNOSIS

TONSILLITIS.



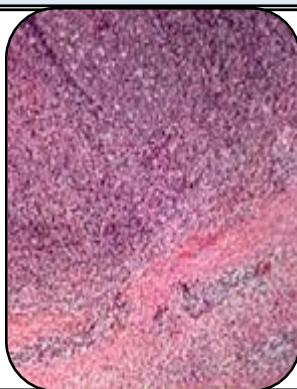

SPECIMEN:

Tonsil.

GROSS:

- 1) Received autolyzed tissue pieces 3x2cm and 2x2cm greyish white.

Microscopy

- 1) Section examined shows Squamous epithelial cell having round nucleus with inflammatory cell and lymphoid follicles.

Note : All biopsy specimen will be stored for 15 (fifteen) days, block and slides for 5 (five) years only from the time of receipt at the laboratory. No request, for any of the above, will be entertained after the due date.

Reference

- i) Rosai and Ackerman's Surgical Pathology.
- ii) Modern Surgical Pathology.

A handwritten signature in black ink, appearing to read 'Gulshan', written over a light blue rectangular background.

Gulshan Yadav, MD
Consultant Pathologist