

Patient Name	Mrs. SUMITRA	Client Name	Shri Balaji Multispeciality	Specimen Received	01/01/2018
Age/Sex	25/F		Hospital-Gurgaon	Specimen Type	Tissue
Patient ID	011801010070	Client Code	MolQ1269CM	Collection Date	01/01/2018
Specimen ID	MOLQ/B-03/18	Ref. Doctor		Report Date	06/01/2018

SURGICAL PATHOLOGY REPORT

Suggestive of benign cystic lesion , Scalp cyst.

DIAGNOSIS

SUGGESTIVE OF BENIGN CYSTIC LESION.

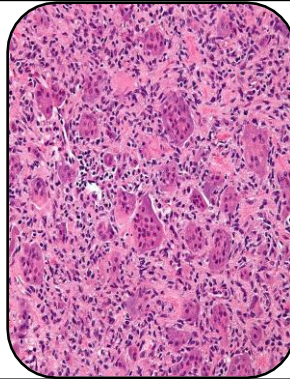

SPECIMEN:

Scalp cyst.

GROSS:

1) Received 3x1.2cm greyish white tissue piece bisect.

Microscopy

1) Section examined shows fibrocollagenous tissue, squamous lining epithelium with hyperkeratosis, blood vessel with keratin flakes.

Note : All biopsy specimen will be stored for 15 (fifteen)days, block and slides for 5(five) years only from the time of receipt at the laboratory. No request ,for any of the above ,will be entertained after the due date.

Reference

- i) Rosai and Ackerman's Surgical Pathology.
- ii) Modern Surgical Pathology.

Gulshan Yadav, MD
Consultant Pathologist