

Patient Name	Mr. NARENDER SHARMA	Client Name	Nova Diagnostics	Specimen Received	27/12/2017
Age/Sex	41/M	Client Code	MolQ1266CM	Specimen Type	Tissue
Patient ID	011712270030	Ref. Doctor		Collection Date	27/12/2017
Specimen ID	MOLQ/B-1044/17			Report Date	30/12/2017

SURGICAL PATHOLOGY REPORT

Benign hyperkeratotic lesion , Hand cyst.

DIAGNOSIS

BENIGN HYPERKERATOTIC LESION.

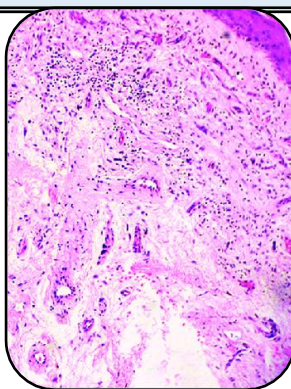

SPECIMEN:

Hand cyst.

GROSS:

1. Received 1x2cm greyish white tissue piece.

Microscopy

- 1) Section examined shows Squamous lining epithelium having round nucleus with hyperkeratosis and parakeratosis with fibrocollagenous tissue, mature adipose cell.
- 2) No malignant and no granuloma seen.

Note : All biopsy specimen will be stored for 15 (fifteen)days, block and slides for 5(five) years only from the time of receipt at the laboratory. No request ,for any of the above ,will be entertained after the due date.

Reference

- i) Rosai and Ackerman's Surgical Pathology.
- ii) Modern Surgical Pathology.

Gulshan Yadav, MD
Consultant Pathologist