

Patient Name	Mr. SURESH	Client Name	Gobind Hospital	Specimen Received	26/12/2017
Age/Sex	50/F	Client Code	MolQ1232CM	Specimen Type	Tissue
Patient ID	011712260114	Ref. Doctor		Collection Date	26/12/2017
Specimen ID	MOLQ/B-104217			Report Date	30/12/2017

SURGICAL PATHOLOGY REPORT

Infected keratinous cyst , Infected cyst back.

DIAGNOSIS

Infected keratinous cyst.

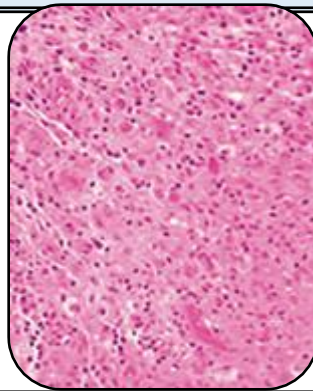

SPECIMEN:

Infected cyst back.

GROSS:

1) Received 3x2cm greyish white tissue piece.

Microscopy

1) Section examined shows Squamous lining epithelium with keratin flakes and inflammatory cells.

Note : All biopsy specimen will be stored for 15 (fifteen)days, block and slides for 5(five) years only from the time of receipt at the laboratory. No request ,for any of the above ,will be entertained after the due date.

Reference

- i) Rosai and Ackerman's Surgical Pathology.
- ii) Modern Surgical Pathology.

Gulshan Yadav, MD
Consultant Pathologist